# Pulmonary arteriovenous malformations in Rendu-Osler-Weber syndrome

Malformações arteriovenosas pulmonares na síndrome de Rendu-Osler-Weber

Cristiane Ferreira de Araújo-Gomes<sup>1</sup>, Carlos Eduardo Virgini-Magalhães<sup>1</sup>, Leonardo Silveira de Castro<sup>1</sup>, Eduardo de Oliveira Rodrigues Neto<sup>1</sup>, Alex Antunes Bezerra<sup>1</sup>, Monica Rochedo Mayall<sup>1</sup>, Cristina Ribeiro Riguetti-Pinto<sup>1</sup>, Felipe Borges Fagundes<sup>1</sup>

#### Abstract

Rendu-Osler-Weber syndrome, also known as hereditary hemorrhagic telangiectasia, is an autosomal dominant hereditary disorder. It is characterized by presence of multiple arteriovenous malformations (AVMs) and telangiectasias. This article reports two cases of patients with Rendu-Osler-Weber syndrome who had pulmonary AVMs and underwent successful endovascular treatment. A brief review of the literature shows that up to 50% of patients with the syndrome have pulmonary AVMs and there is usually a positive family history in these patients. These pulmonary AVMs are multiple in 30% of cases and are associated with the most severe disease complications. Most patients are asymptomatic, even in the presence of AVMs with right-left shunts. When these shunts exceed 25% of the total blood volume, dyspnea, cyanosis, digital clubbing, and extracardiac murmurs may occur. Endovascular treatment is safe and offers control of complications from hereditary hemorrhagic telangiectasia and is currently the treatment of choice for these lesions.

Keywords: embolization, therapeutic; arteriovenous fistula; telangiectasia, hereditary hemorrhagic; Rendu-Osler-Weber.

#### Resumo

A síndrome de Rendu-Osler-Weber, também conhecida como telangiectasia hemorrágica hereditária, é uma doença hereditária autossômica dominante. Ela é caracterizada pela presença de múltiplas malformações arteriovenosas e telangiectasias. Este artigo relata dois casos de pacientes com síndrome de Rendu-Osler-Weber que apresentaram malformações arteriovenosas pulmonares e foram submetidos a tratamento endovascular com sucesso. Uma breve revisão da literatura mostra que até 50% dos pacientes com a síndrome têm malformações arteriovenosas pulmonares e geralmente há um histórico familiar positivo nesses pacientes. Em 30% dos casos, elas são múltiplas e estão associadas a complicações mais graves da doença. A maioria dos pacientes é assintomática, mesmo na presença de malformações arteriovenosas com *shunt* direito-esquerdo. Quando esses *shunts* excedem 25% do volume total de sangue, podem surgir dispneia, cianose, baqueteamento digital e sopros extracardíacos. O tratamento endovascular oferece segurança e controle das complicações da telangiectasia hemorrágica hereditária, sendo atualmente o tratamento de escolha para essas lesões.

Palavras-chave: embolização terapêutica; fístula arteriovenosa; telangiectasia hemorrágica hereditária; Rendu-Osler-Weber.

How to cite: Araújo-Gomes CF, Virgini-Magalhães CE, Castro LS, et al. Pulmonary arteriovenous malformations in Rendu-Osler-Weber syndrome. J Vasc Bras. 2024;23:e20230133. https://doi.org/10.1590/1677-5449.202301332

<sup>1</sup>Universidade do Estado do Rio de Janeiro – UERJ, Hospital Universitário Pedro Ernesto – HUPE, Rio de Janeiro, RJ, Brasil. Financial support: None.

Conflicts of interest: No conflicts of interest declared concerning the publication of this article. Submitted: September 06, 2023. Accepted: December 11, 2023.

The study was carried out at Serviço de Cirurgia Vascular, Hospital Universitário Pedro Ernesto (HUPE), Universidade do Estado do Rio de Janeiro (UERJ), Rio de Janeiro, RJ, Brazil.

Ethics committee approval: This study was approved by the Research Ethics Committee at the institution to which the authors are affiliated (decision number 4.783.689, Ethics Appraisal Submission Certificate: 47568021.5.0000.5259).

Copyright<sup>®</sup> 2024 The authors. This is an Open Access article distributed under the terms of the Creative Commons Attribution License, which permits unrestricted use, distribution, and reproduction in any medium, provided the original work is properly cited.

### INTRODUCTION

Rendu-Osler-Weber syndrome (ROWS), or hereditary hemorrhagic telangiectasia (HHT), is an autosomal dominant disease with estimated prevalence of 1/5,000.<sup>1</sup> It is characterized by presence of multiple arteriovenous malformations (AVMs) and telangiectasias. These AVMs may develop or expand over time in the liver, lungs, and brain. They frequently form large left-right (L-R) shunts, increasing cardiac output, causing desaturation of arterial blood, and giving rise to venous emboli that can reach the peripheral circulation.<sup>2</sup> ROWS shortens life expectancy by an average of 7 years.<sup>3</sup>

This study describes endovascular treatment of two cases of patients with ROWS and pulmonary AVMs and presents a brief review of the literature on this rare disease.

# PART IA – CLINICAL SITUATION

The patient was a 47-year-old female whose clinical presentation began in 2018 with progressive dyspnea and falling oxygen saturation (SaO<sub>2</sub>). Clinical work-up revealed normal pulmonary auscultation, dyspnea in response to medium effort, and digital clubbing. Her prior history of disease included an ischemic stroke at 26 years of age, with no motor or functional sequelae, hospital admission for pneumonia, requiring mechanical ventilation, and prior surgery due to renal and hepatic abscesses, 11 months previously. She also reported a history of prior treatment for erythrocytosis, leukopenia, thrombocytopenia, and polyglobuly.

A chest angiotomography (angio-CT) confirmed the image of AVMs (Figure 1) with normal spirometry. Her deteriorating respiratory status with dyspnea in response to minimal effort and  $SaO_2$  less than 65% in room air imposed a dilemma: conservative treatment dependent on home oxygen therapy or intervention? The best of the available intervention options was embolization of the AVMs, since conventional surgical treatment was associated with greater risk and morbidity for the clinical case in question.

# PART IIA – WHAT WAS DONE

The patient was admitted for treatment of pulmonary AVMs. The procedure was performed under general anesthesia, with the patient maintaining  $SaO_2$  at around 80% throughout the operation, despite oxygen therapy.

We obtained femoral access with the Seldinger technique and catheterized the pulmonary arteries, identifying the AVMs (Figure 2). Each AVM underwent selective catheterization and embolization according to its diameter. The AVM in the lower left lobe was embolized with six Nester pushable coils <sup>®</sup> 14-12 (Figure 3A and 3B). The smaller caliber, peripheral AVM was embolized with a single Nester pushable coil <sup>®</sup> 14-12 (Figure 4A and 4B).

Other large caliber AVMs (Figure 5A) were embolized together with a 16 mm Amplatzer II device. We used the last ring of the plug to occlude the ostium of the artery feeding the smaller AVM (Figure 5B, arrow). SaO2 increased to 96% immediately after release of the devices.

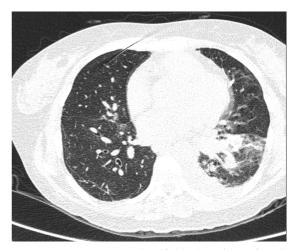

**Figure 1.** Angiotomography of the chest (case 1) with hypervascularized nodular lesions characteristic of arteriovenous malformations.

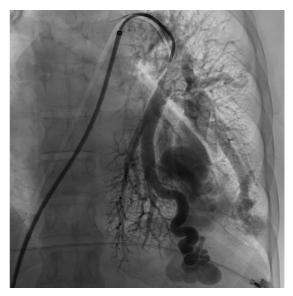

**Figure 2.** Selective arteriography identifying voluminous pulmonary arteriovenous malformations (case 1).

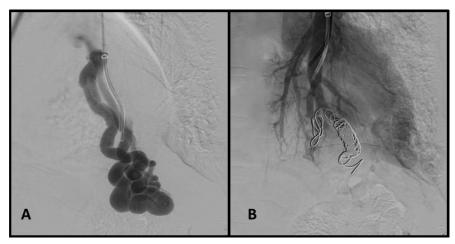

**Figure 3.** Embolization of arteriovenous malformations in case 1. (A) Selective catheterization of the arteriovenous malformation in the lower right lobe; and (B) result immediately after embolization with six pushable coils.

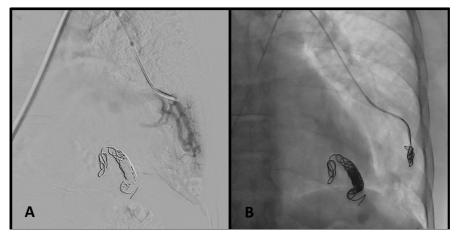

**Figure 4.** Embolization of arteriovenous malformations in case 1. (A) Selective catheterization of peripheral arteriovenous malformation; and (B) deployment of pushable coil.

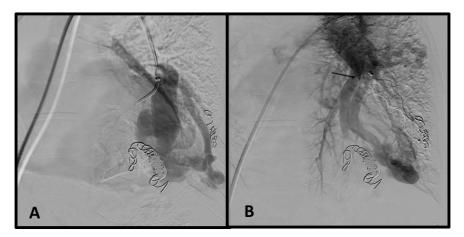

**Figure 5.** Embolization of arteriovenous malformations in case 1. (A) Selective catheterization of voluminous arteriovenous malformation; and (B) deployment of Amplatzer<sup>\*</sup> plug. Detail (arrow) of deployment of the last ring of the plug to occlude the smaller caliber arteriovenous malformation.

On the second postoperative day (POD), the patient suffered intense chest pain, which was treated with analgesia, achieving full resolution within 48 hours. She was discharged from hospital on the fifth POD,

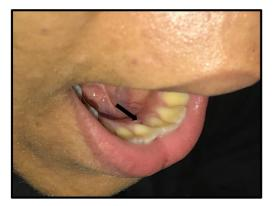

Figure 6. Physical examination of the patient (case 2) - normal, except for a small telangiectasia in the oral cavity.

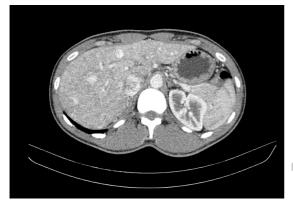

**Figure 7.** Angiotomography identified multiple nodular hypervascularized images in the hepatic parenchyma compatible with arteriovenous malformations (case 2).

maintaining  $SaO_2$  at 96%. Four years after the intervention, the patient remains in outpatient follow-up with the pulmonology service, is clinically stable, and has preserved functional capacity.

### PART IB – CLINICAL SITUATION

An asymptomatic 20-year-old male patient was referred for clinical investigation of a radiological finding of a pulmonary mass in the right hemithorax during an admission exam. During the guided patient history, he reported self-limiting nosebleed episodes during childhood and adolescence and bleeding from the gingiva and tongue, without repercussions. He had a positive family history of similar episodes of nosebleeding. The only physical examination finding was a small telangiectasia in the oral cavity (Figure 6).

A transthoracic echocardiogram using the microbubbles technique revealed an ejection fraction of 69%, with an L-R pulmonary shunt. An upper digestive endoscopy found evidence of gastric vascular angiectasias and small caliber esophageal varicose veins (BAVENO VI). A chest angio-CT confirmed AVM in the upper and lower lobes of the right lung and also identified multiple hypervascularized nodular images in the liver, also compatible with AVMs (Figure 7).

The dilemma in this case, in an asymptomatic patient, was to decide between conservative management and prophylactic intervention in the lesions. In view of the risk of major bleeding from the lesion, and because this was a young patient, we recommended endovascular treatment of the pulmonary lesions.

### PART IIB – WHAT WAS DONE

The patient underwent embolization of the AVMs using the same technique described in case 1. The voluminous AVM in the lower right lobe was treated with an Amplatzer II plug<sup>®</sup> 16 mm (Figure 8).

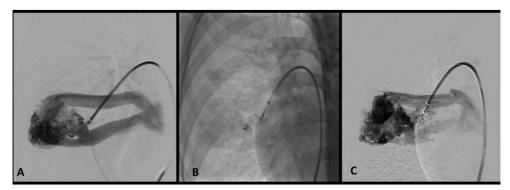

**Figure 8.** Treatment sequence of the voluminous arteriovenous malformation (case 2). (A) Selective catheterization of arteriovenous malformation in the lower right lobe; and (B) deployment of the Amplatzer<sup>\*</sup> plug. Control arteriography (C) still shows flow through the plug mesh, which is to be expected immediately after deployment.

The smaller AVMs were embolized with pushable Nester<sup>®</sup> 14-12 coils, four units in the lower lobe (Figure 9A and 9B) and two units in the upper lobe (Figure 10A and 10B). Postoperative recovery was free from complications and the patient was discharged from hospital on POD 3.

An angio-CT ordered for 12-month follow-up showed a large de novo AVM in the lower right lobe, adjacent to the embolization material. We decided to perform another embolization procedure, since this was a high-flow AVM involving a risk of higher-volume bleeding. We used 10 pushable Nester<sup>®</sup> 14-12 coils (Figure 11A and 11B). The patient was discharged from hospital on POD 2. Four years after the first intervention, he remains in outpatient follow-up with the pulmonology service and is asymptomatic with preserved functional capacity.

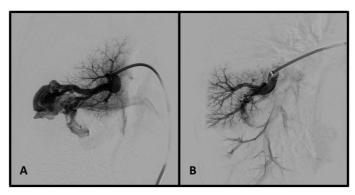

**Figure 9.** Embolization of arteriovenous malformations in case 2. Selective catheterization of arteriovenous malformation in the lower right lobe (A) and control angiography after embolization with four pushable coils (B).

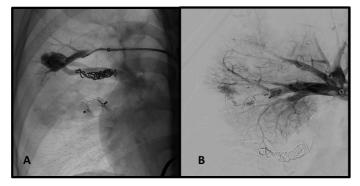

**Figure 10.** Embolization of arteriovenous malformations in case 2. Selective catheterization of the arteriovenous malformation in the upper right lobe (A) and control angiography after embolization with two pushable coils (B).

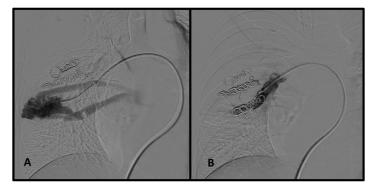

Figure 11. Reintervention in case 2. Selective catheterization and identification of a de novo arteriovenous malformation adjacent to the occluder plug deployed in the first procedure (A) and control angiography after embolization with ten pushable coils (B).

### DISCUSSION

The ROWS syndrome is diagnosed on the basis of clinical criteria and can be confirmed by identification of two gene mutations (endoglin and ACVRL-1), which are present in 90% of mutations related to this disease.<sup>4,5</sup>

The signs and symptoms can be subtle, even in adulthood. Nosebleeding is the most common symptom, is present in more than 90% of the patients, is recurrent, and frequently causes anemia.<sup>2,6</sup> Another characteristic lesion is macular telangiectasia, affecting the face, tongue, ears, hands, trunk, and feet.<sup>7</sup>

Pulmonary lesions include AVMs and, less frequently, pulmonary hypertension. The majority of the clinical complications of this disease are related to pulmonary AVMs causing L-R arteriovenous shunt.<sup>8</sup>

Up to 50% of patients with ROWS have pulmonary AVMs and there is generally a positive family history in these patients. In 30% of cases, AVMs are multiple, 10% are bilateral, and they are generally located in the lower lobes.<sup>4,9,10</sup>

The majority of patients are asymptomatic, even when they have AVMs causing L-R shunts. When these shunts exceed 25% of total blood volume, dyspnea, cyanosis, digital clubbing, and extracardiac murmurs can emerge. Hepatic AVMs can also be seen, in 32 to 78% of patients.<sup>8</sup>

The natural course of these lesions is not benign. Infections are related to L-R shunts and to emboli passing into the systemic circulation. Paradoxical emboli can cause cerebral abscess or infarction in 5 to 14% of patients and the risk may be higher in patients with multiple pulmonary AVMs, especially when the feeder artery exceeds 3 mm in diameter.<sup>9</sup> Sites of infection and abscesses include kidneys, knees, spinal marrow, liver, and soft tissues.<sup>8</sup> Overall mortality among patients with arteriovenous fistulas can be as high as 15.8%.<sup>11</sup>

ROWS is easily recognized in patients with the classic triad of nosebleeds, telangiectasia, and family history, but can be difficult to diagnose in many patients. In 2000, four diagnostic criteria, known as the Curaçao criteria, were defined to facilitate identification and diagnosis (Table 1).<sup>6,12</sup>

Up until the end of the 1970s, the treatment choices for pulmonary AVMs were pulmonary lobectomy, wedge resection of the segment involved, or direct surgical ligature of the arteriovenous fistula. Nowadays, embolization has become the standard treatment, given its lower impact in terms of the morbidity and mortality accrued by the intervention.<sup>10</sup>

Selection of pulmonary AVMs for embolization is based on the diameter of the feeder artery,

although embolization may still be appropriate at diameters less than 3 mm. In several uncontrolled series, embolization has proven effective and demonstrated a good safety profile, with rare complications, high technical success rates, and significant improvement of oxygenation. Pulmonary AVMs can recanalize after successful treatment in up to 25% of cases.13 Small pulmonary AVMs may grow in up to 18% of cases. Recanalization of previously embolized feeder arteries is the most common mechanism leading to identification of persistent AVMs. Amplatzer<sup>®</sup> plugs used alone or in conjunction with coils can reduce procedure time and reduce recanalization.<sup>14,15</sup> The risk factors for recanalization after coil embolization include feeder artery enlargement, proximal placement of coils, and too few units of coils employed.14

The embolization procedure can provoke benign complications, such as pain and pleural effusion, which improve with symptomatic treatment. Significant complications such as symptomatic pulmonary infarct and systemic device migration through the AVM are observed rarely and can be avoided by careful placement and fitting of the sizes of the coils or occluder plugs to the vessels of the AVM. Gaseous emboli, transitory angina, cardiac arrhythmia, deep venous thrombosis, and pneumothorax are even rarer.<sup>10</sup>

Long-term follow-up is described using angio-CT, which identifies evolution of the AVM after treatment and growth of small residual AVMs, which are common in HHT.<sup>6</sup>

Pulmonary AVMs are associated with the more severe complications of ROWS. Endovascular treatment offers safety and control of complications and is currently the treatment of choice for these lesions.

This study was approved by the Research Ethics Committee at the institution to which the authors are affiliated (decision number 4.783.689, Ethics Appraisal Submission Certificate: 47568021.5.0000.5259).

#### Table 1. Curaçao criteria.

1. Multiple telangiectasias at typical sites (face, lips, hands, and oral cavity)

2. Recurrent nosebleeds

**3.** AVMs with visceral involvement (pulmonary, hepatic, cerebral, gastrointestinal, or spinal)

4. Family history (first degree relative with ROWS)

**Note:** The diagnosis of ROWS is definitive if three criteria are present; possible or suspected if two criteria are positive; and improbable if only one criterion is identified. AVMs = arteriovenous malformations; ROWS = Rendu-Osler-Weber syndrome.

# REFERENCES

- Kjeldsen AD, Vase P, Green A. Hereditary haemorrhagic telangiectasia: a population-based study of prevalence and mortality in Danish patients. J Intern Med. 1999;245(1):31-9. http://dx.doi. org/10.1046/j.1365-2796.1999.00398.x. PMid:10095814.
- McDonald J, Bayrak-Toydemir P, Pyeritz RE. Hereditary hemorrhagic telangiectasia: an overview of diagnosis, management, and pathogenesis. Genet Med. 2011;13(7):607-16. http://dx.doi. org/10.1097/GIM.0b013e3182136d32. PMid:21546842.
- Sabbà C, Pasculli G, Suppressa P, et al. Life expectancy in patients with hereditary haemorrhagic telangiectasia. QJM. 2006;99(5):327-34. http://dx.doi.org/10.1093/qjmed/hcl037. PMid:16595564.
- Bofarid S, Hosman AE, Mager JJ, Snijder RJ, Post MC. Pulmonary vascular complications in hereditary hemorrhagic telangiectasia and the underlying pathophysiology. Int J Mol Sci. 2021;22(7):3471. http://dx.doi.org/10.3390/ijms22073471. PMid:33801690.
- Garcia RID, Cecatto SB, Costa KS, Angélico FV Jr, Uvo IP, Rapoport PB. Síndrome de Rendu-Osler-Weber: tratamento clínico e cirúrgico. Rev Bras Otorrinolaringol. 2003;69(4):577-80. http://dx.doi.org/10.1590/S0034-72992003000400022.
- Faughnan ME, Palda VA, Garcia-Tsao G, et al. International guidelines for the diagnosis and management of hereditary haemorrhagic telangiectasia. J Med Genet. 2011;48(2):73-87. http://dx.doi. org/10.1136/jmg.2009.069013. PMid:19553198.
- Juares AJC, Dell'Aringa AR, Nardi JC, Kobari K, Rodrigues VLMGM, Perches RM Fo. Rendu-Osler-Weber syndrome: case report and literature review. Braz J Otorhinolaryngol. 2008;74(3):452-7. http://dx.doi.org/10.1016/S1808-8694(15)30582-6. PMid:18661022.
- Cottin V, Dupuis-Girod S, Lesca G, Cordier J-F. Pulmonary vascular manifestations of hereditary hemorrhagic telangiectasia (Rendu-Osler disease). Respiration. 2007;74(4):361-78. http://dx.doi. org/10.1159/000103205. PMid:17641482.
- Halefoglu AM. Rendu-Osler-Weber syndrome presenting with pulmonary arteriovenous fistula. Australas Radiol. 2005;49(3):242-5. http://dx.doi.org/10.1111/j.1440-1673.2005.01422.x. PMid:15932469.
- Prasad V, Chan RP, Faughnan ME. Embolotherapy of pulmonary arteriovenous malformations: efficacy of platinum versus stainless steel coils. J Vasc Interv Radiol. 2004;15(2):153-60. http://dx.doi. org/10.1097/01.RVI.0000106390.63463.05. PMid:14963181.
- Lantz KE, Armstrong SQ, Butt F, Wang ML, Hardman R, Czum JM. Arteriovenous malformations in the setting of Osler-Weber-Rendu: what the radiologist needs to know. Curr Probl Diagn Radiol. 2022;51:375-91. PMid:33827770.

- Fuchizaki U, Miyamori H, Kitagawa S, Kaneko S, Kobayashi K. Hereditary haemorrhagic telangiectasia (Rendu-Osler-Weber disease). Lancet. 2003;362(9394):1490-4. http://dx.doi.org/10.1016/ S0140-6736(03)14696-X. PMid:14602446.
- Majumdar S, McWilliams JP. Approach to pulmonary arteriovenous malformations: a comprehensive update. J Clin Med. 2020;9(6):1927. http://dx.doi.org/10.3390/jcm9061927. PMid:32575535.
- Ratnani R, Sutphin PD, Koshti V, et al. Retrospective comparison of pulmonary arteriovenous malformation embolization with the polytetrafluoroethylene-covered nitinol microvascular plug, AMPLATZER plug, and coils in patients with hereditary hemorrhagic telangiectasia. J Vasc Interv Radiol. 2019;30(7):1089-97. http://dx.doi.org/10.1016/j.jvir.2019.02.025. PMid:31147241.
- Dupuis-Girod S, Cottin V, Shovlin CL. The lung in hereditary hemorrhagic telangiectasia. Respiration. 2017;94(4):315-30. http://dx.doi.org/10.1159/000479632. PMid:28850955.

#### Correspondence

Carlos Eduardo Virgini-Magalhães Universidade do Estado do Rio de Janeiro – UERJ, Hospital Universitário Pedro Ernesto – HUPE, Serviço de Cirurgia Vascular, Secretaria da Cirurgia Vascular e Endovascular Boulevard Vinte e Oito de Setembro, 77, 4º andar - Vila Isabel CEP 20551-030 - Rio de Janeiro (RJ), Brasil Tel: +55 (21) 99100-1597 / +55 (21) 2868-8643 E-mail: cevirgini@gmail.com

#### Author information

CFAG, LSC, EORN, AAB, MRM and FBF - Primary physicians, Serviço de Cirurgia Vascular, Hospital Universitário Pedro Ernesto (HUPE), Universidade do Estado do Rio de Janeiro (UERJ). CEVM - Associate professor, Faculdade de Ciências Médicas (FCM), Universidade do Estado do Rio de Janeiro (UERJ); Head of Department, Serviço de Cirurgia Vascular, Hospital Universitário Pedro Ernesto (HUPE), Universidade do Estado do Rio de Janeiro (UERJ). CRRP - Assistant professor, Faculdade de Ciências Médicas (FCM), Universidade do Estado do Rio de Janeiro (UER).

#### Author contributions

Conception and design: CFAG, AAB, EORN, FBF Analysis and interpretation: CFAG, LSC, MRM Data collection: CFAG, EORN, LSC, CRRP, FBF Writing the article: CFAG, CAB Critical revision of the article: CFAG, CEVM Final approval of the article\*: CFAG, CEVM, AAB, EORN, LSC, MRM, CRRP, FBF Statistical analysis: N/A. Overall responsibility: CFAG

\*All authors have read and approved of the final version of the article submitted to J Vasc Bras.